The Ear



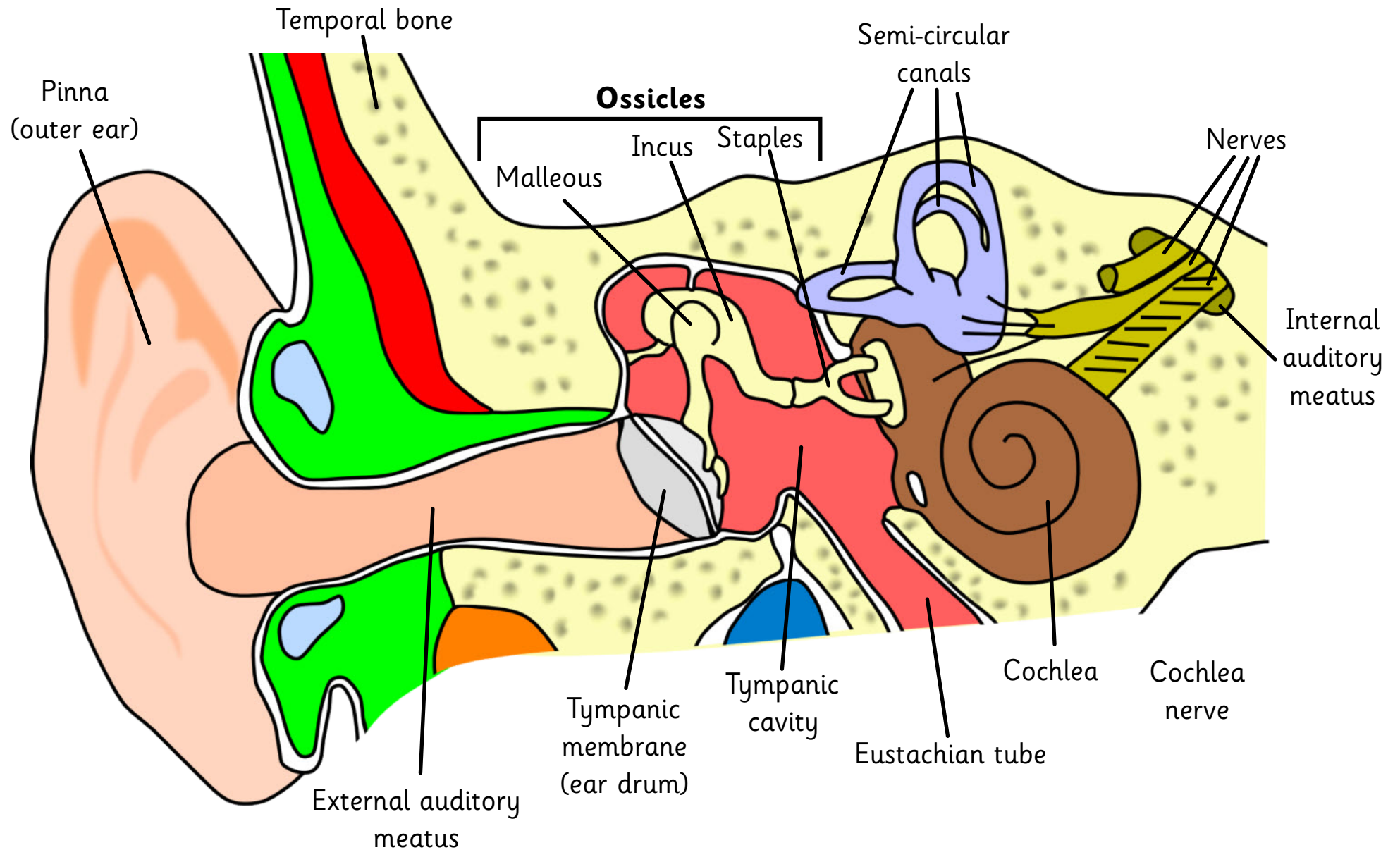

The Ear



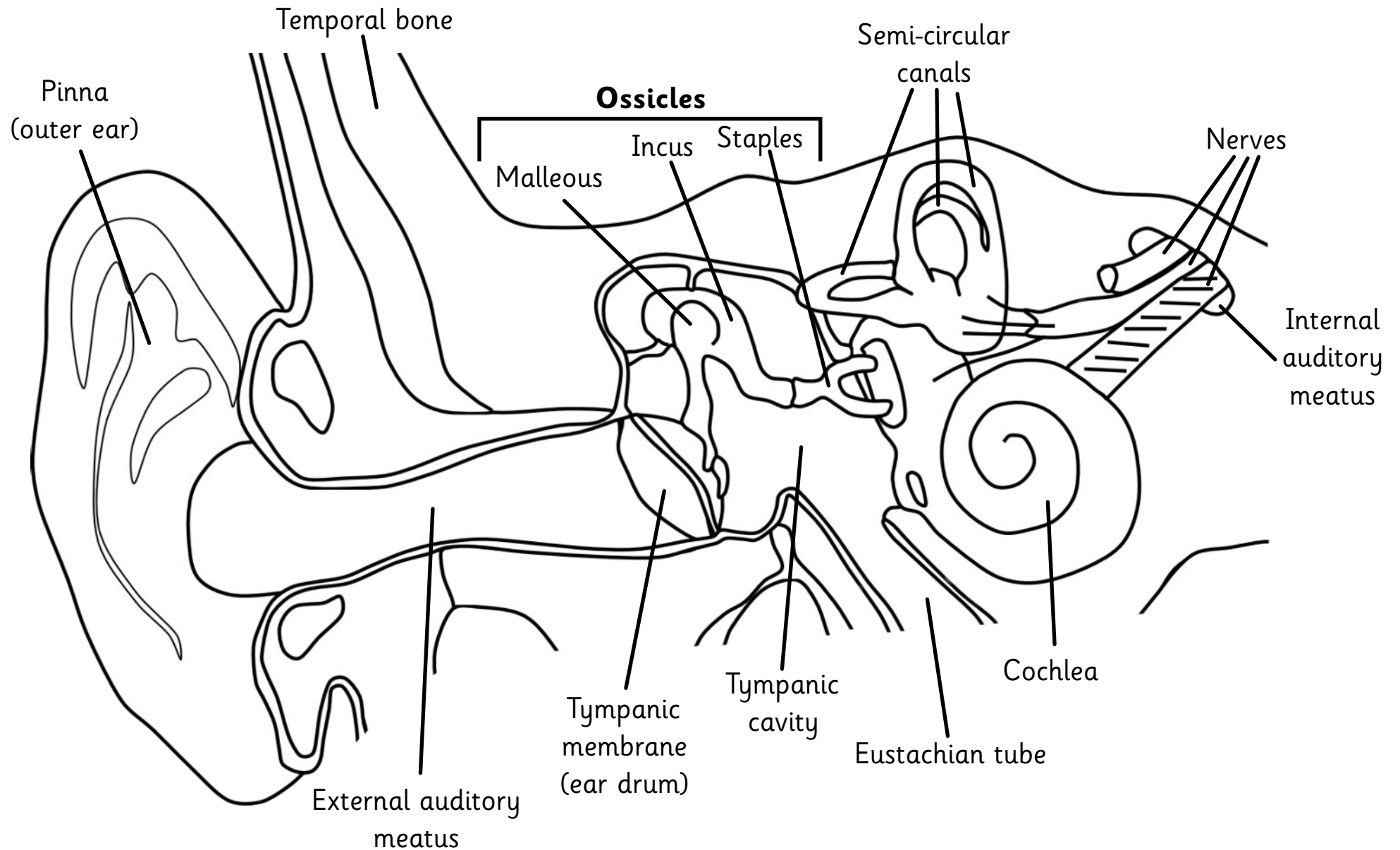

Label the ear



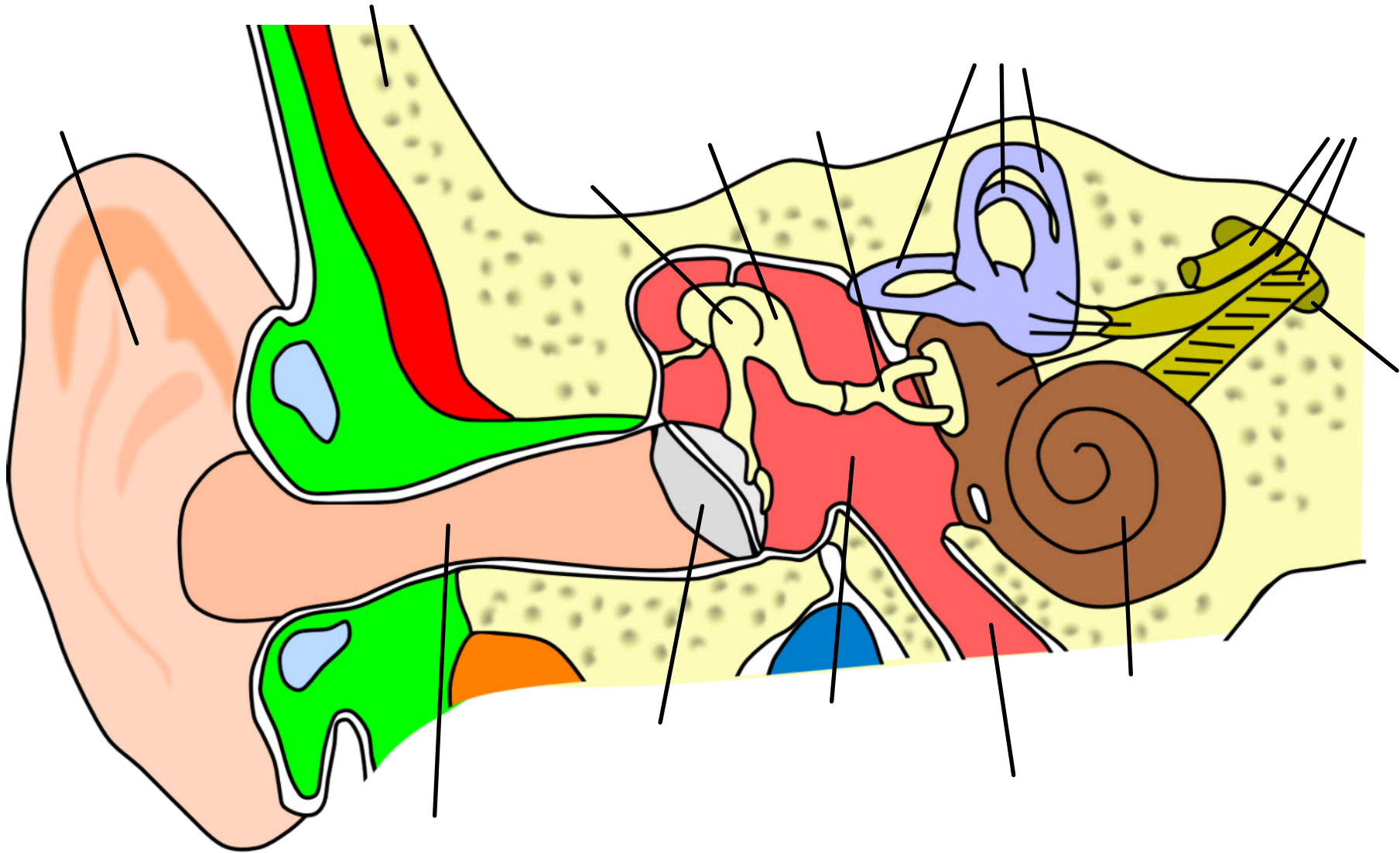

internal auditory meatus, cochlea, eustachian tube, tympanic cavity,
pinna, temporal bone, malleus, incus, stapes, semi-circular canals,
nerves, tympanic membrane, external auditory meatus

Label the ear



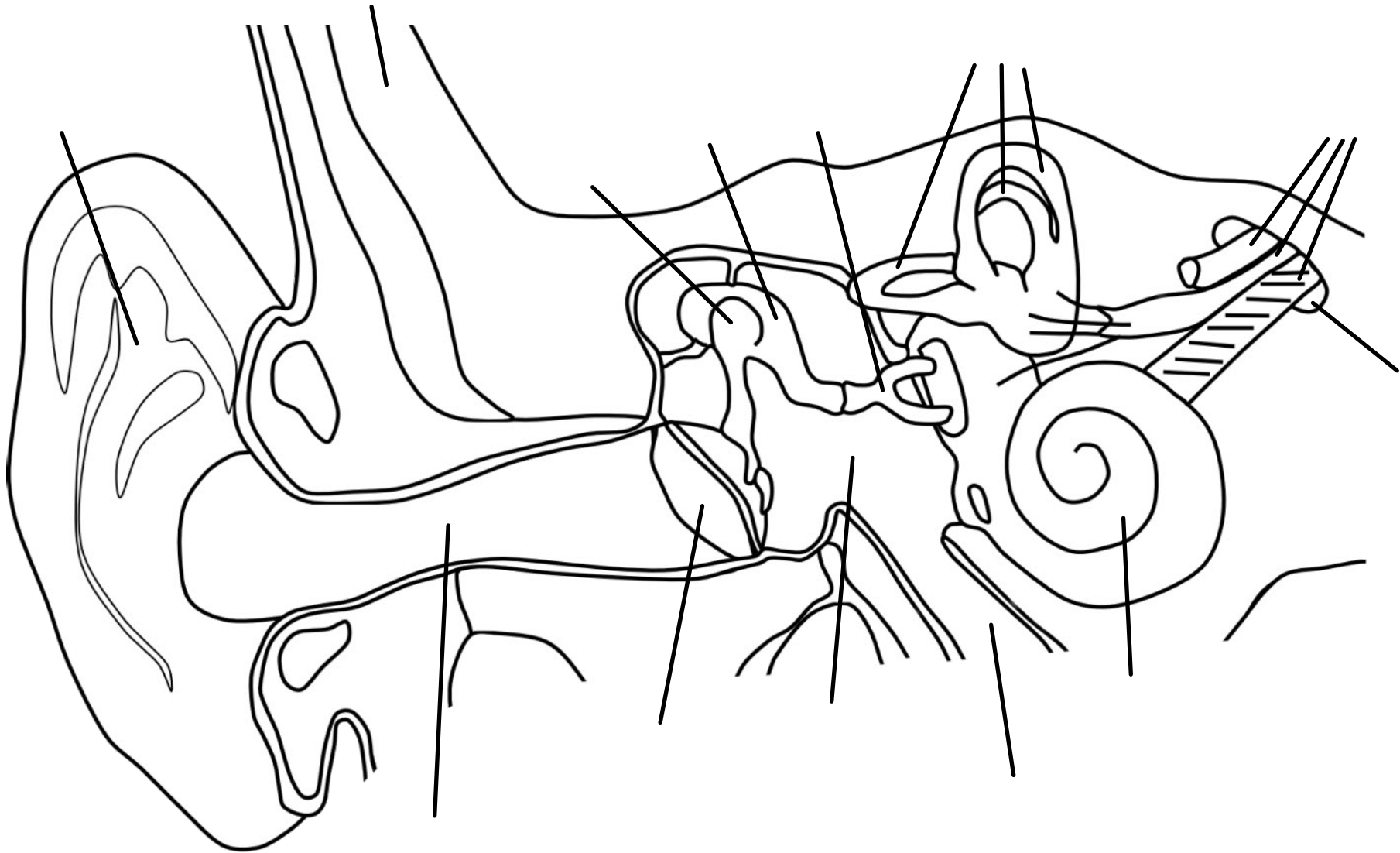

internal auditory meatus, cochlea, eustachian tube, tympanic cavity, pinna, temporal bone, malleus, incus, stapes, semi-circular canals, nerves, tympanic membrane, external auditory meatus